



BREAST CENTRES NETWORK

Synergy among Breast Units

會

Arcispedale Santa Maria Nuova - Reggio Emilia, Italy

General Information



New breast cancer cases treated per year 500

Breast multidisciplinarity team members 20

Radiologists, surgeons, pathologists, medical oncologists, radiotherapists and nurses

Clinical Director: Giancarlo Bisagni, MD

The Breast Unit of Reggio Emilia Ospedale S. Maria Nuova was established in 2009 as a result of a more-than-20-year-long multidisciplinary approach to breast cancer diagnosis and treatment. We offer a coordinated approach provided by a team of experts in all fields involved in breast diseases including all steps from risk assessment to long term follow up.

The multidisciplinary team, constituted by oncologists, radiologists, radiation oncologists, pathologists and surgeons, meets every two week for patient's evaluation and for the definition of diagnostic and therapeutic strategies. The Breast Unit provides care for all stages BC: neo- and adjuvant chemotherapy, oncoplastic and conserving surgery, breast reconstruction, radio-guided surgery, treatment of locally advanced and metastatic BC, rehabilitative and psychological support. Our strategy is to tailor individualized treatment according to clinical stage and tumor biology.

Arcispedale Santa Maria Nuova

Viale Risorgimento 80 42100 Reggio Emilia,

Phone: +390522296858 Fax: +390522296854

E-mail: bisagni.giancarlo@asmn.re.it

Web-site: www.asmn.re.it

Available services

- ✓ Radiology
- ✓ Breast Surgery
- ☑ Reconstructive/Plastic Surgery
- ✓ Pathology
- Medical Oncology
- ✓ Radiotherapy

- ✓ Nuclear Medicine
- Rehabilitation
- ✓ Genetic Counselling
- ✓ Data Management
- ✓ Psycho-oncology
- ✓ Breast Nurses

- ✓ Social Workers
- ✓ Nutritional Counselling
- ✓ Survivorship Groups
- ☐ Sexual Health Counselling
- ✓ Supportive and Palliative Care
- ✓ Integrative Medicine

Radiology

- ✓ Dedicated Radiologists 3
 ✓ Mammograms per year 25000
 ✓ Breast radiographers
- ✓ Screening program✓ Verification for
- non-palpable breast lesions
- on specimen

 ✓ Axillary US/US-guided
- FNAB
- Clinical Research

- Available imaging equipment
- Mammography
- ✓ Ultrasound
- ✓ Magnetic Resonance Imaging (MRI)
- Available work-up imaging equipment
- ✓ Computer Tomography
- ✓ Ultrasound
- ✓ Magnetic Resonance Imaging (MRI)
- ✓ PET/CT scan
- Primary technique for localizing non-palpable lesions
- ☐ Hook-wire (or needle localization)
- ☐ Charcoal marking/tattooing

3

ROLL: radio-guided occult lesion localization

Available breast tissue sampling equipment

- Stereotactic Biopsy (Mammography quided)
 - ☑ Core Biopsy (Tru-cut)
 - ☐ Vacuum assisted biopsy
- ✓ Ultrasound-guided biopsy
- Fine-needle aspiration biopsy (FNAB, cytology)
- Core Biopsy
- ☐ Vacuum assisted biopsy
- ☐ MRI-guided biopsy
- Core Biopsy
- ☐ Vacuum assisted biopsy

Breast Surgery

- ✓ New operated cases per year (benign and malignant) 470✓ Dedicated Breast Surgeons 5
- ✓ Surgeons with more than 50 surgeries per year
- ✓ Breast Surgery beds✓ Breast Nurse specialists5
- ☑ Breast Nurse specialists☑ Outpatient surgery
- ☑ Intra-operative evaluation of sentinel node
- Reconstruction performed by Breast Surgeons
- Clinical Research

- Primary technique for staging the axilla
- Axillary lymph node dissection
- ✓ Sentinel lymph node biopsy:
- ☐ Blue dye technique
- ✓ Radio-tracer technique
- ☐ Blue dye + Radio-tracer
- Axillary sampling

athology Dedicated Breast Pathologists 2 Available studies Cytology Haematoxylin & eosin section (H&E) Surgical specimen Sentinel node Core biopsy Frozen section (FS) Surgical specimen Sentinel node Immunohistochemistry stain (IHC) Estrogen receptors Progesterone receptors HER-2 Ki-67	Remodelling after breast-conserving surgery Reconstruction after mastectomy: Two-stage reconstruction (tissue expander followed brimplant) One-stage reconstruction Autogenous tissue flap Latissimus dorsi flap Transverse rectus abdominis (TRAM) Free-flaps (free TRAM, DIEP, SIEA, gluteal, etc.) Surgery on the contralateral breast for symmetry lipofilling
Pathology Dedicated Breast Pathologists 2 Available studies Cytology Haematoxylin & eosin section (H&E) Surgical specimen Sentinel node Core biopsy Frozen section (FS) Surgical specimen Sentinel node Immunohistochemistry stain (IHC) Estrogen receptors Progesterone receptors HER-2 Ki-67	Reconstruction after mastectomy: Two-stage reconstruction (tissue expander followed brimplant) One-stage reconstruction Autogenous tissue flap Latissimus dorsi flap Transverse rectus abdominis (TRAM) Free-flaps (free TRAM, DIEP, SIEA, gluteal, etc.) Surgery on the contralateral breast for symmetry lipofilling
Pathology Dedicated Breast Pathologists 2 Available studies Cytology Haematoxylin & eosin section (H&E) Surgical specimen Sentinel node Core biopsy Frozen section (FS) Surgical specimen Sentinel node Immunohistochemistry stain (IHC) Estrogen receptors Progesterone receptors HER-2 Ki-67	 ✓ Two-stage reconstruction (tissue expander followed by implant) ✓ One-stage reconstruction ✓ Autogenous tissue flap ✓ Latissimus dorsi flap ☐ Transverse rectus abdominis (TRAM) ☐ Free-flaps (free TRAM, DIEP, SIEA, gluteal, etc.) ✓ Surgery on the contralateral breast for symmetry ✓ lipofilling
Pathology Dedicated Breast Pathologists Available studies Cytology Haematoxylin & eosin section (H&E) Surgical specimen Sentinel node Core biopsy Frozen section (FS) Surgical specimen Sentinel node Immunohistochemistry stain (IHC) Estrogen receptors Progesterone receptors HER-2 Ki-67	Autogenous tissue flap Latissimus dorsi flap Transverse rectus abdominis (TRAM) Free-flaps (free TRAM, DIEP, SIEA, gluteal, etc.) Surgery on the contralateral breast for symmetry lipofilling
Pathology Dedicated Breast Pathologists Available studies Cytology Haematoxylin & eosin section (H&E) Surgical specimen Sentinel node Core biopsy Frozen section (FS) Surgical specimen Sentinel node Immunohistochemistry stain (IHC) Estrogen receptors Progesterone receptors HER-2 Ki-67	Latissimus dorsi flap Transverse rectus abdominis (TRAM) Free-flaps (free TRAM, DIEP, SIEA, gluteal, etc.) Surgery on the contralateral breast for symmetry lipofilling
Pathology Dedicated Breast Pathologists Available studies Cytology Haematoxylin & eosin section (H&E) Surgical specimen Sentinel node Core biopsy Frozen section (FS) Surgical specimen Sentinel node Immunohistochemistry stain (IHC) Estrogen receptors Progesterone receptors HER-2 Ki-67	Free-flaps (free TRAM, DIEP, SIEA, gluteal, etc.) Surgery on the contralateral breast for symmetry lipofilling
Pathology Dedicated Breast Pathologists Available studies Cytology Haematoxylin & eosin section (H&E) Surgical specimen Sentinel node Core biopsy Frozen section (FS) Surgical specimen Sentinel node Immunohistochemistry stain (IHC) Estrogen receptors Progesterone receptors HER-2 Ki-67	Surgery on the contralateral breast for symmetry
Pathology Dedicated Breast Pathologists Available studies Cytology Haematoxylin & eosin section (H&E) Surgical specimen Sentinel node Core biopsy Frozen section (FS) Surgical specimen Sentinel node Immunohistochemistry stain (IHC) Estrogen receptors Progesterone receptors HER-2 Ki-67	lipofilling
Pathology Dedicated Breast Pathologists Available studies Cytology Haematoxylin & eosin section (H&E) Surgical specimen Sentinel node Core biopsy Frozen section (FS) Surgical specimen Sentinel node Immunohistochemistry stain (IHC) Estrogen receptors Progesterone receptors HER-2 Ki-67	
Dedicated Breast Pathologists Available studies Cytology Haematoxylin & eosin section (H&E) Surgical specimen Sentinel node Core biopsy Frozen section (FS) Surgical specimen Sentinel node Immunohistochemistry stain (IHC) Estrogen receptors Progesterone receptors HER-2 Ki-67	Other special studies available
Dedicated Breast Pathologists Available studies Cytology Haematoxylin & eosin section (H&E) Surgical specimen Sentinel node Core biopsy Frozen section (FS) Surgical specimen Sentinel node Immunohistochemistry stain (IHC) Estrogen receptors Progesterone receptors HER-2 Ki-67	Other special studies available
Available studies Cytology Haematoxylin & eosin section (H&E) Surgical specimen Sentinel node Core biopsy Frozen section (FS) Surgical specimen Sentinel node Immunohistochemistry stain (IHC) Estrogen receptors Progesterone receptors HER-2 Ki-67	Other special studies available
 ✓ Cytology ✓ Haematoxylin & eosin section (H&E) ✓ Surgical specimen ✓ Sentinel node ✓ Core biopsy ✓ Frozen section (FS) ✓ Surgical specimen ✓ Sentinel node ✓ Immunohistochemistry stain (IHC) ✓ Estrogen receptors ✓ Progesterone receptors ✓ HER-2 ✓ Ki-67 	
 ✓ Haematoxylin & eosin section (H&E) ✓ Surgical specimen ✓ Sentinel node ✓ Core biopsy ✓ Frozen section (FS) ✓ Surgical specimen ✓ Sentinel node ✓ Immunohistochemistry stain (IHC) ✓ Estrogen receptors ✓ Progesterone receptors ✓ HER-2 ✓ Ki-67 	raket Fluorescence in-situ Hybridization for HER-2 gene (FISH
 ✓ Surgical specimen ✓ Sentinel node ✓ Core biopsy ✓ Frozen section (FS) ✓ Surgical specimen ✓ Sentinel node ✓ Immunohistochemistry stain (IHC) ✓ Estrogen receptors ✓ Progesterone receptors ✓ HER-2 ✓ Ki-67 	Oncotype Dx (21-gene assay)
✓ Sentinel node ✓ Core biopsy ✓ Frozen section (FS) ✓ Surgical specimen ✓ Sentinel node ✓ Immunohistochemistry stain (IHC) ✓ Estrogen receptors ✓ Progesterone receptors ✓ HER-2 ✓ Ki-67	MammaPrint (70-gene microarray)
 ✓ Core biopsy ✓ Frozen section (FS) ✓ Surgical specimen ✓ Sentinel node ✓ Immunohistochemistry stain (IHC) ✓ Estrogen receptors ✓ Progesterone receptors ✓ HER-2 ✓ Ki-67 	Prediction Analysis of Microarray 50-gene set (PAM 50)
 ✓ Frozen section (FS) ✓ Surgical specimen ✓ Sentinel node ✓ Immunohistochemistry stain (IHC) ✓ Estrogen receptors ✓ Progesterone receptors ✓ HER-2 ✓ Ki-67 	arameters included in the final pathology report
✓ Frozen section (FS) ✓ Surgical specimen ✓ Sentinel node ✓ Immunohistochemistry stain (IHC) ✓ Estrogen receptors ✓ Progesterone receptors ✓ HER-2 ✓ Ki-67	Pathology stage (pT and pN)
✓ Sentinel node ✓ Immunohistochemistry stain (IHC) ✓ Estrogen receptors ✓ Progesterone receptors ✓ HER-2 ✓ Ki-67	Tumour size (invasive component in mm)
 ✓ Immunohistochemistry stain (IHC) ✓ Estrogen receptors ✓ Progesterone receptors ✓ HER-2 ✓ Ki-67 	Histologic type
Immunohistochemistry stain (IHC) ✓ Estrogen receptors ✓ Progesterone receptors ✓ HER-2 ✓ Ki-67	Tumor grade
✓ Progesterone receptors✓ HER-2✓ Ki-67	ER/PR receptor status
M HER-2 ✓ Ki-67	HER-2/neu receptor status
☑ Ki-67	Peritumoural/Lymphovascular invasion
	Margin status
	MIB1
ledical Oncology	
ledical Oncology	

diotherapy	
✓ Dedicated Radiation Oncologists ✓ Clinical Research	Available techniques after breast-conserving surgery (including experimental)
Cimical Research	
	Whole-Breast RT (WBRT)
	✓ Partial breast irradiation (PBI):✓ External beam PBI
	☐ Interstitial brachytherapy
	Targeted brachytherapy (MammoSite, SAVI applicator, other devices)
	✓ Intra-operative RT (IORT)
ultidisciplinary Meeting (MDM) / Tumour Board	(TB)
Regular MDM/TB for case management discussion	Specialties/services participating in MDM/TB
☐ Twice a week	✓ Radiology
Weekly	✓ Breast Surgery
☑ Every two weeks	✓ Reconstructive/Plastic Surgery
Other Schedule	✓ Pathology
Cases discussed at MDM/TB	✓ Medical Oncology
	☑ Radiotherapy
Preoperative cases	☐ Genetic Counselling
Postoperative cases	☐ Breast Nurse Service
	✓ Psycho-oncology
	lacksquare rehabilitation, nuclear medicine
urther Services and Facilities	
Nuclear Medicine	Genetic Counselling
✓ Lymphoscintigraphy	✓ Specialist Providing Genetic Counselling/Risk assessment
☑ Bone scan	service: Dedicated Clinical Geneticist
☑ Positron Emission Tomography (PET)	✓ Medical Oncologist
☑ PET/CT scan	☐ Breast Surgeon
Rehabilitation	General Surgeon
	General Surgeon Gynaecologist
Prosthesis service	
✓ Physiotherapy	Genetic Testing available
☑ Lymph-oedema treatment	Surveillance program for high-risk women
	Data Management
	☑ Database used for clinical information
	☑ Data manager available

Contact details **Clinical Director** Giancarlo Bisagni, MD Medical Oncologist bisagni.giancarlo@asmn.re.it +390522296858 Radiology Pier Paolo Pataccini, MD Head Of Radiology Department pataccini.pierpaolo@asmn.re.it +390522296369 Rita Vacondio, MD Staff Of Radiology Department vacondio.rita@asmn.re.it +390522296369 Sara Ravaioli, MD Staff Of Radiology Department ravaioli.sara@asmn.re.it +390522296369 Chiara Coriani, MD Staff Of Radiology Department coriani.chiara@asmn.re.it +390522296369 **Breast Surgery** Guglielmo Ferrari, MD Head Of Breast Surgery Dpt. ferrari.guglielmo@asmn.re.it +390522295823 Filomena De Bonis, MD Staff Of Breast Surgery Dpt. debonis.filomena@asmn.re.it +390522295823 **Reconstructive Surgery** Fabio Castagnetti, MD Staff Of Breast Surgery Dpt. castagnetti.fabio@asmn.re.it +390522295823 **Pathology** Moira Foroni, MD Staff Of Pathology Department foroni.moira@asmn.re.it +390522296226 Moira Ragazzi, MD Staff Of Pathology Department ragazzi.moira@asmn.re.it +390522296226 Cristina Bassano, PhD Staff Of Pathology Department bassano.cristina@asmn.re.it +390522296226 **Medical Oncology** Giancarlo Bisagni, MD Head Of the Breast Unit bisagni.giancarlo@asmn.re.it +390522296858 Staff Of Oncology Department Gabriella Moretti. MD +390522296696 moretti.gabriella@asmn.re.it Staff Of Oncology Department +390522296601 Alessandra Bologna, MD bologna.alessandra@asmn.re.it Radiotherapy Cinzia lotti, MD Head Of Radiotherapy Dpt. +390522296261 iotti.cinzia@asmn.re.it Maria Galeandro, MD Staff Of Radiotherapy Dpt. galeandro.maria@asmn.re.it +390522296261

How to reach us



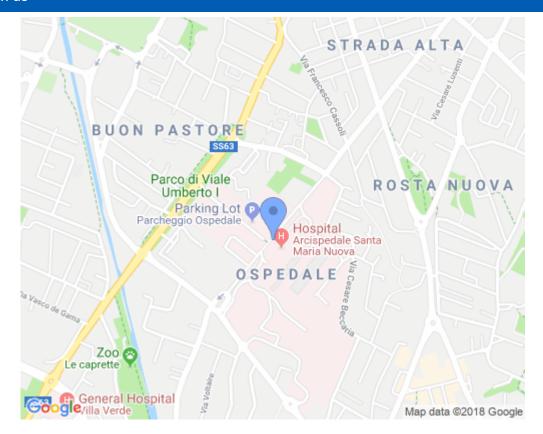

Arcispedale Santa Maria Nuova

Viale Risorgimento 80

42100 Reggio Emilia,

Phone: +390522296858 Fax: +390522296854

E-mail: bisagni.giancarlo@asmn.re.it

Web-site: www.asmn.re.it

From airport:

Reggio Emilia has no airport. The airports of Milan and Bologna are respectively 120 Km and 90 km faraway, on average 1h 30' drive on the highway.

By train:

Several national trains regularly arrive in Reggio Emilia either directly or with a call in Bologna. From the railway station it takes about 10 minutes by bus: line 1 or minibus H.

By bus or sub-way/underground:

The Hospital is inside the city, therefore it is served by 2 buses both from city center and railway station: line n° 1 and minibus H (every 10-15 minuts).

By car:

Coming from the highway A1 Bologna-Milano, 'Reggio Emilia' exit is unique.

Last modified: 19 January 2016